SUNKARI RADHA

30/12/2020 11:40:52

65 Years

Female

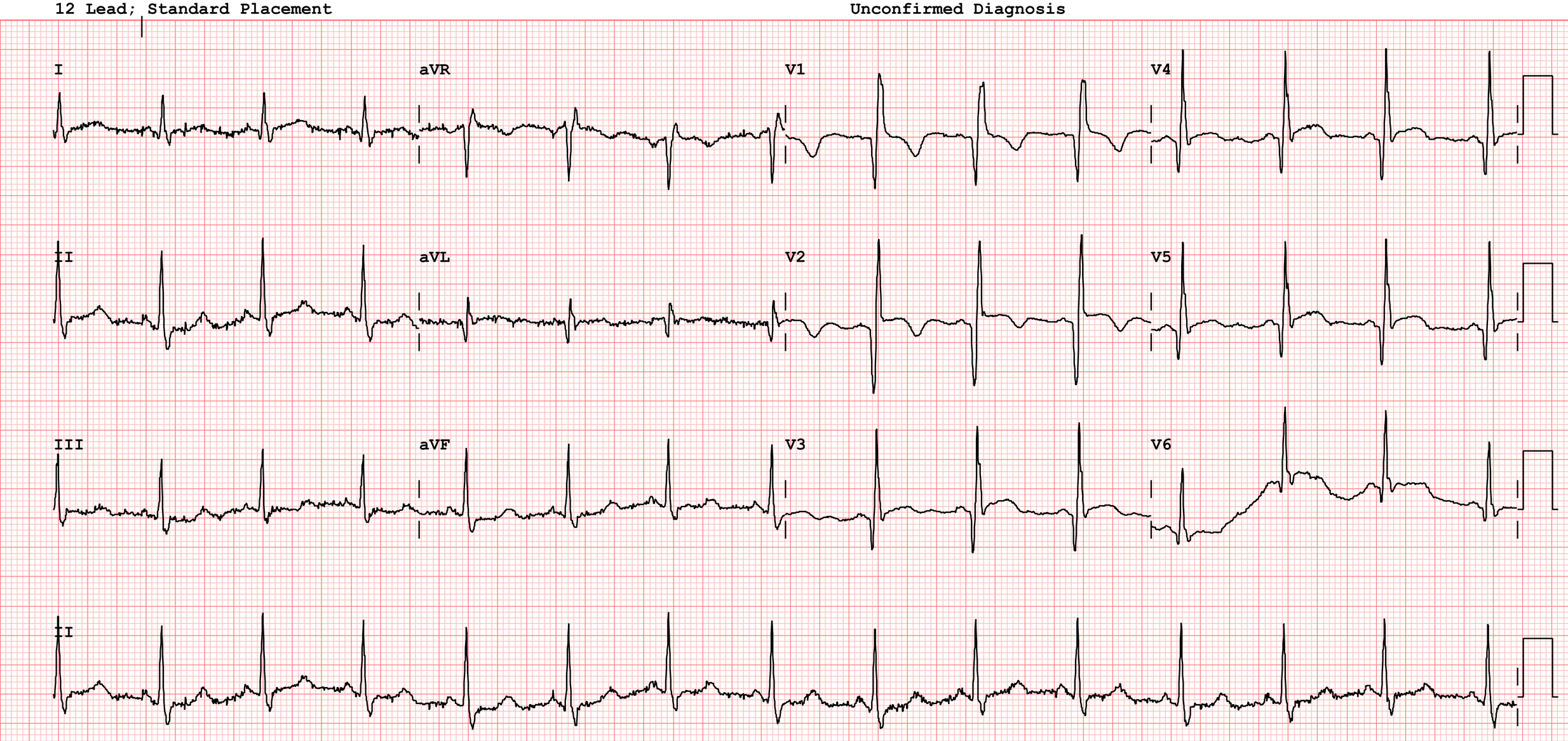
SRINIVASA HEART CENTRE,HNK,WGL.

Rate	86	. SINUS RHYTHM	normal P axis, V-rate 50- 99
RR	698	. BORDERLINE SHORT PR INTERVAL	PR int <120mS
PR	110	. INCOMPLETE RIGHT BUNDLE BRANCH BLOCK	QRSd >112, terminal axis(90,270)
QRSD	119	. ABNORMAL LATERAL Q WAVES	Q >35mS, V5 V6 I aVL
QT	427	. PROBABLE ANTEROSEPTAL INFARCT, RECENT	Q, ST>0.15mV, T neg, V1-V2
QTcB	511		
QTcF	481		
--AXIS--			
P	54		
QRS	70		
T	38		

- ABNORMAL ECG -

12 Lead; Standard Placement

Unconfirmed Diagnosis



Device:

Speed: 25 mm/sec

Limb: 10 mm/mV

Chest: 10.0 mm/mV

F 60~ 0.15-150 Hz

100B CL

P?